



**Cover caption:** Arrow demonstrating collapsed struts of stent retriever at the proximal cavernous bend in a flow model from the manuscript by Kaneko N *et al.*

**Editor**

Felipe C. Albuquerque

**Commissioning Editor**

Michael Chen

**Associate Editors**

Alessandra Biondi  
Christophe Cognard  
Lucas Eljovich  
David Fiorella  
Joshua Hirsch  
William Mack  
J Mocco  
Laurent Pierot

**Associate Editors, Basic Science**

Matthew Gounis  
Tomoki Hashimoto

**Assistant Editors, Social Media**

Reade DeLeacy  
Andrew Ducruet  
Kyle Fargen  
Ashutosh Jadhav

**Editor Emeritus**

Robert W. Tarr

**SNIS Executive Director**

Marie Williams

**Editorial Office**

Journal of NeuroInterventional Surgery BMJ  
Publishing Group Ltd  
BMA House  
Tavistock Square  
London, WC1H 9JR, UK  
E: [info.jnis@bmjgroup.com](mailto:info.jnis@bmjgroup.com)

**Guidelines for authors and reviewers**

Full instructions are available online at <http://JNIS.bmj.com/fora>. Articles must be submitted electronically <http://mc.manuscriptcentral.com/jnis>. Authors retain copyright but are required to grant JNIS an exclusive licence to publish <http://JNIS.bmj.com/fora/licence.dtl>

ISSN: 1759-8478 (print)

ISSN: 1759-8486 (online)

Twitter: @JNIS\_BMJ

**Disclaimer:** While every effort is made by the publishers and editorial board to see that no inaccurate or misleading data, opinions, or statements appear in this Journal, they wish to make it clear that the data and opinions appearing in the articles and advertisements herein are the responsibility of the contributor or advertiser concerned.

Accordingly, the publishers and the Society of NeuroInterventional Surgery, the editorial committee and their respective employees, officers and agents, accept no liability whatsoever for the consequences of any such inaccurate or misleading data, opinion or statement. While every effort is made to ensure that drug doses and other quantities are presented accurately, readers are advised that new methods and techniques involving drug usage, described within this Journal, should only be followed in conjunction with the drug manufacturer's own published literature.

**Copyright:** © 2019 Society of NeuroInterventional Surgery. All rights reserved; no part of this publication may be reproduced, stored in a retrieval system or transmitted in any form or by any means, electronic, mechanical, photocopying, recording or otherwise without prior permission.

Journal of NeuroInterventional Surgery, ISSN 1759-8478, is published monthly by BMJ Publishing Group Ltd, BMA House, Tavistock Square, London WC1H 9JR, UK. The US annual subscription price is \$272. Airfreight and mailing in the USA by agent named Worldnet Shipping Inc., 156-15, 146th Avenue, 2nd Floor, Jamaica, NY 11434, USA. Periodicals Postage Paid at Jamaica NY 11431.

US Postmaster: Send address changes to Journal of NeuroInterventional Surgery, Worldnet Shipping Inc., 156-15, 146th Avenue, 2nd Floor, Jamaica, NY 11434, USA. Subscription records are maintained at: BMJ, 12th Floor, Southgate House, Wood Street, Cardiff CF10 1GH, UK. Air Business Ltd is acting as our mailing agent.

**Contents**

**Editor's column**

**99** Social media and predictors of traditional citations: insights from the Journal of NeuroInterventional Surgery  
*A P Jadhav, A F Ducruet, R de Leacy, K M Fargen*

**Commentary**

**101** Storm rising! The Obamacare exchanges will catalyze change: why physicians need to pay attention to the weather  
*J A Hirsch, T Leslie-Mazwi, G N Nicola, J Milburn, C Kirsch, D A Rosman, C Gilligan, L Manchikanti*

**Ischemic Stroke**

**107** Current evidence for anesthesia management during endovascular stroke therapy: updated systematic review and meta-analysis  
*N Goyal, K Malhotra, M F Ishfaq, G Tsvigoulis, C Nickele, D Hoyt, A S Arthur, A V Alexandrov, L Eljovich*

**114** Association between age and outcomes following thrombectomy for anterior circulation emergent large vessel occlusion is determined by degree of recanalisation  
*M V Jayaraman, T Kishkovich, G L Baird, M L Hemendinger, E L Tung, S Yaghi, S Cutting, A Saad, T M Burton, B Mac Grory, R A Haas, K L Furie, R A McTaggart*

**119** Stent retrievers with segmented design improve the efficacy of thrombectomy in tortuous vessels  
*N Kaneko, Y Komuro, H Yokota, S Tateshima*

**123** Prognosis of asymptomatic intracranial hemorrhage after endovascular treatment  
*Y Hao, W Liu, H Wang, W Zi, D Yang, W Wang, X Tian, F Guo, P Jin, Y Xiong, X Liu, G Xu*

**127** Intraprocedural predictors of post-stent retriever thrombectomy subarachnoid hemorrhage in middle cerebral artery stroke  
*P P Ng, T C Larson, C W Nichols, M M Murray, K L Salzman, R H Smith*

**133** Permanent implantation of the Solitaire device as a bailout technique for large vessel intracranial occlusions  
*S U Ahmed, J Mann, J Houde, E Barber, M E Kelly, L Peeling*

**137** Leukoaraiosis severity and outcomes after mechanical thrombectomy with stent-retriever devices in acute ischemic stroke  
*Y Guo, W Zi, Y Wan, S Zhang, B Sun, X Shang, S Li, Y Bai, Z Li, D Zheng, X Liu*

**141** Larger ACE 68 aspiration catheter increases first-pass efficacy of ADAPT technique  
*J E Delgado Almandoz, Y Kayan, A N Wallace, R M Tarrel, J L Fease, J M Scholz, A M Milner, P Roohani, M Mulder, M L Young*

**147** Half bolus dose of intravenous abciximab is safe and effective in the setting of acute stroke endovascular treatment  
*F Delgado, R Oteros, E Jimenez-Gomez, I Bravo Rey, M D Bautista, R Valverde Moyano*

**Hemorrhagic Stroke**

**153** Towards the Clinical utility of CFD for assessment of intracranial aneurysm rupture – a systematic review and novel parameter-ranking tool  
*L Liang, D A Steinman, O Brina, C Chnafa, N M Cancelliere, V M Pereira*

**159** Factors influencing the incidence and treatment of intracranial aneurysm and subarachnoid hemorrhage: time trends and socioeconomic disparities under an universal healthcare system  
*W K Lee, C W Oh, H Lee, K S Lee, H Park*

**166** Transient in-stent stenosis at mid-term angiographic follow-up in patients treated with SILK flow diverter stents: incidence, clinical significance and long-term follow-up  
*F Essbahiheen, H AlQahyani, T M Almansoori, E A Cora, S Patro, V Tsehmeister-Abitbul, B Drake, H Lesiuk, S N Finitsis, D Iancu*

**171** A clinical comparison of Atlas and LVIS Jr stent-assisted aneurysm coiling  
*B A Gross, W J Ares, A F Ducruet, A P Jadhav, T G Jovin, B T Jankowitz*

**MORE CONTENTS ►**



This article has been chosen by the Editor to be of special interest or importance and is freely available online.



This article has been made freely available online under the BMJ Journals open access scheme. See <http://authors.bmj.com/open-access/>



Member since 2009

This journal is a member of and subscribes to the principles of the Committee on Publication Ethics

<http://publicationethics.org/>



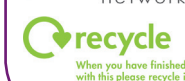

## Clinical Neurology

- 175** Venous sinus stenting lowers the intracranial pressure in patients with idiopathic intracranial hypertension  
*A Patsalides, C Oliveira, J Wilcox, K Brown, K Grover, Y P Gobin, M J Dinkel*
- 179** Transvenous coil embolization with intra-operative cone beam CT assistance in the treatment of hypoglossal canal dural arteriovenous fistulae  
*M T Crockett, A H Y Chiu, T P Singh, W McAuliffe, T J Phillips*

## New Devices

- 184** SAFE study (Safety and efficacy Analysis of FRED Embolic device in aneurysm treatment): 1-year clinical and anatomical results  
*L Pierot, L Spelle, J Berge, A-C Januel, D Herbreteau, M Aggour, M Piotin, A Biondi, X Barreau, C Mounayer, C Papagiannaki, J-P Lejeune, J-Y Gaurvrit, A-L Derelle, E Chabert, V Costalat*

- 190** Novel aspiration catheter design for acute stroke thrombectomy  
*T D Long, D F Kallmes, R Hanel, T Shigematsu, A M Halaszyn, J Wolter, A Berenstein*

- 196** Transient in-stent stenosis: a common finding after flow diverter implantation  
*R Mühl-Benninghaus, A Haußmann, A Simgen, T Tomori, W Reith, U Yilmaz*

## Neuroimaging

- 200** NCCT and CTA-based imaging protocol for endovascular treatment selection in late presenting or wake-up strokes  
*T Santos, A Carvalho, A A Cunha, M Rodrigues, T Gregório, L Paredes, H Costa, J M Roriz, J Pinho, M Veloso, S Castro, P Barros, M Ribeiro*
- 205** Clinical evaluation of volume of interest imaging combined with metal artifact reduction reconstruction techniques in coiling and stent assisted coiling during neurointerventional procedures  
*Q Zhang, H Zhao, Q Sun, J Han, H Zhang, T Shan, W Pan, C Gu, R Xu, G Mao*