

1 **SUPPLEMENTARY MATERIAL**

2
3
4 **Supplementary Table.** Demographics of patients with ICAD treated exclusively with the
5 Tigertriever device.

6
7 **Number n=25**

Age $\mu \pm$ SD	60 \pm 17.5
Male gender n (%)	14 (56)
Race, n (%)	
White	23 (92)
NIHSS score baseline $\mu \pm$ SD	17 \pm 5
Baseline CT ASPECTS $\mu \pm$ SD	8 \pm 1
Previous MI/CAD	5 (20)
Previous AIS/TIA	5 (20)
Intravenous tPA	16 (64)
Proximal occlusion location n (%)	
MCA (M1)	15 (60)
MCA (M2)	6 (24)
ICA	3 (12)
Basilar	1 (4)

8
9 MI: Myocardial infarction; CAD: Coronary artery disease; AIS: Acute ischemic stroke;
10 TIA: Transient ischemic attack; MCA: Middle cerebral artery; ICA: Internal cerebral
11 artery.
12
13
14
15
16
17
18
19
20
21
22
23
24
25
26
27
28
29
30
31
32

33
34
35**Supplemental Figures.**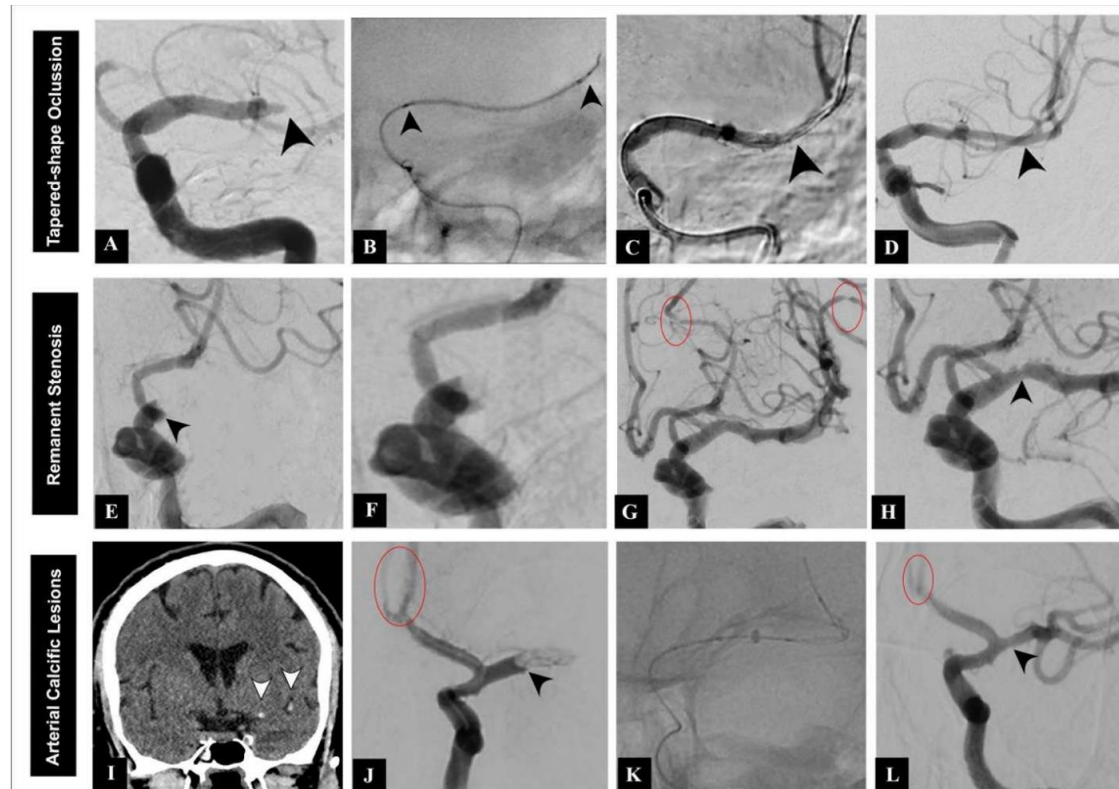 36
37
38
39
40
41
42
43
44
45
46
47
48
49
50
51
52
53
54

Figure 1. Criteria for the diagnosis of intracranial atherosclerotic disease (ICAD). (A-D) Example of a tapered occlusion. (A) Middle cerebral artery (MCA) M1 portion with tapered occlusion (arrowhead panel A). (B-C) The Tigertriever is navigated to the occluded MCA, and then unsheathed (B, arrowheads show the proximal and distal markers of the device. C, arrowhead shows constriction of the device at the site of the occlusion). Complete recanalization (TICI 3) after thrombectomy with Tigertriever device (arrowhead panel D). (E-H) MCA occlusion with remanent stenosis after thrombectomy (H, arrowhead), suggestive of atherosclerotic disease. (G) Several other arterial segments with segmental narrowing suggestive of ICAD are visualized (G, red cycles). (I-L) Non-contrast computed tomography (NCCT) shows arterial calcific lesions (I, white arrows) in the same location of the occlusion. Other areas of arterial narrowing suggestive of ICAD can be seen in the anterior communicating arteries (J, red circle). A clot can be seen in the DSA (J, arrowhead), at the same location where there is a hyperdense lesion in the coronal view of the NCCT (I, arrowhead). (K) The Tigertriever is deployed and mechanical thrombectomy is performed with support of an intermediate catheter. (L) Complete recanalization is achieved (arrowhead panel L).



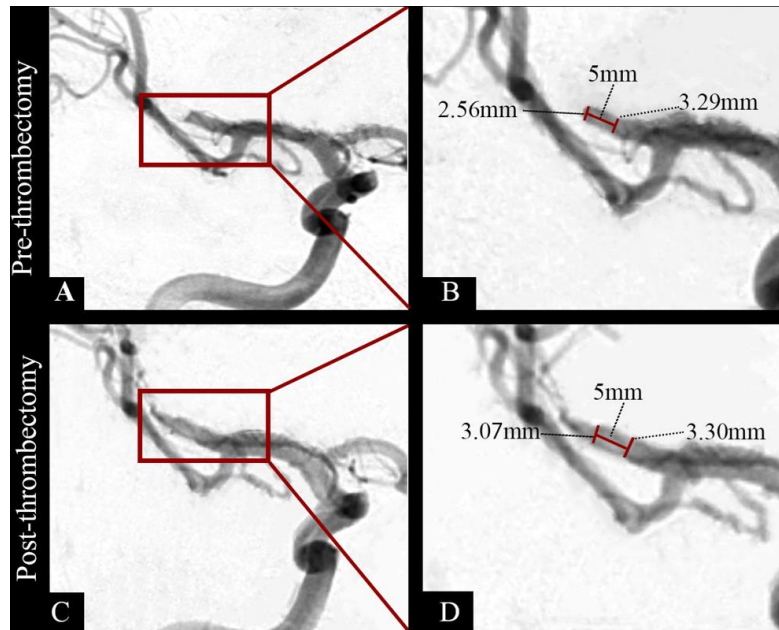

55
56
57
58
59
60
61
62
63
64
65
66
67
68
69
70
71
72
73
74
75
76
77
78
79
80
81
82
83

Figure 2. Intraluminal measurements: (A) M2 occlusion of the right middle cerebral artery (MCA). (B) Pre- thrombectomy vessel diameter at the proximal vessel and at the site of occlusion. For consistency, the transverse diameter of the proximal artery was always measured 5 mm from the occlusion site. (C) Complete revascularization is achieved after mechanical thrombectomy with the Tigertriever device. (D) Post-thrombectomy measurements at the level where the occlusion occurred displayed increased vessel caliber (3.07 mm vs 2.56 mm), without significant change in the proximal arterial segment (3.30 vs 3.29 mm). The distance between the measurement of the proximal vessel and the occlusion site (5 mm) remains constant in the pre- and post-thrombectomy measurements.

84



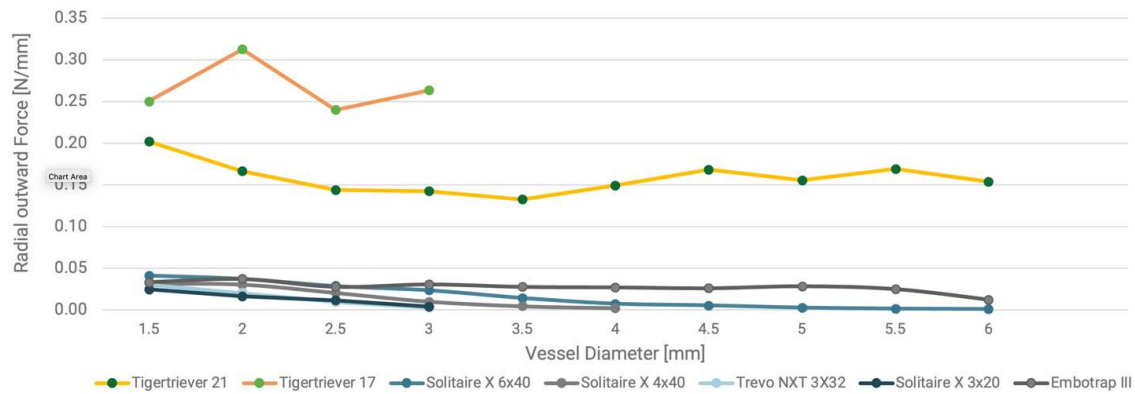

85

86

87

88

89

90

91

92

93

94

95

96

97

98

99

100

101

102

103

104

105

106

107

108

109

110

111

112

113

114

115

116

117

118

119

Figure 3. Comparison of the radial force of different stentriever. In vitro comparison of the radial force exerted by the Tigertrievers 21 and 17 with other commercially available stent retrievers. The Tigertriever device has a consistently higher radial force across various vessel diameters.



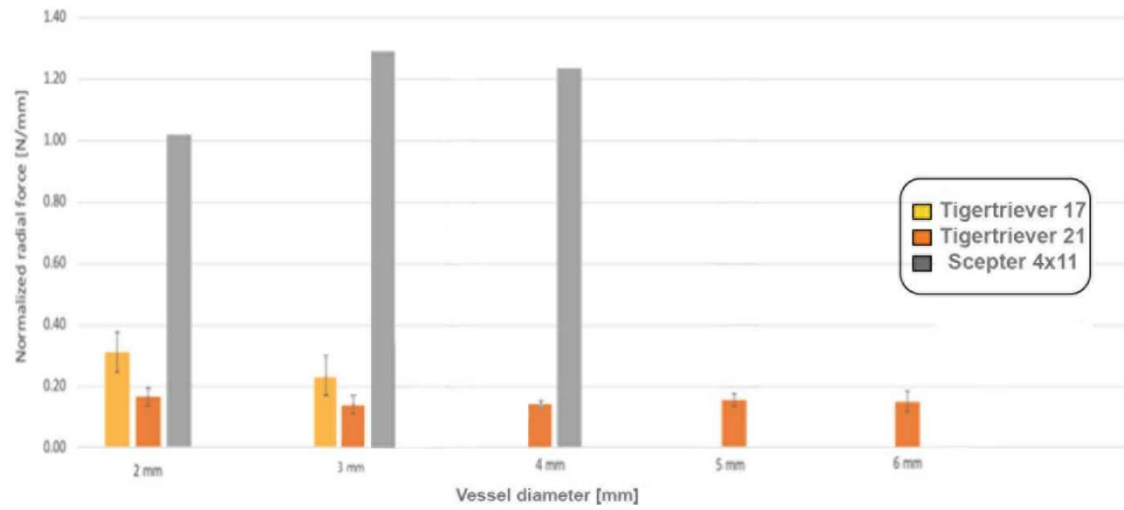

120
121
122
123
124

Figure 4. Comparison of the radial force of Tiger stentriever with Percutaneous transluminal angioplasty (PTA) balloons. In vitro comparison of the radial force exerted by the Tigerstentriever 17 and 21 with PTA balloons in different vessel diameters. The radial force of PTA balloons is constantly higher