



Cover image: Transfemoral optical coherence tomography near the middle cerebral artery bifurcation of a cadaver demonstrates an early origin of the anterior temporal artery (upper left). From Lopes *et al.* page 291.

Editor

Robert W Tarr (USA)

Associate Editors

Felipe Albuquerque (USA)

David Fiorella (USA)

Joshua Hirsch (USA)

Charles Prestigiacomo (USA)

Osama Zaidat (USA)

Assistant Editor, Point-Counterpoint

Section

Kristine Blackham (USA)

Assistant Editor, Book Review Section

Albert Yoo (USA)

SNIS Executive Director

Marie Williams, CAE

Editorial Office

Journal of NeuroInterventional Surgery BMJ

Publishing Group Ltd

BMA House

Tavistock Square

London, WC1H 9JR, UK

T: +44 (0)20 7383 6170

F: +44 (0)20 7383 6668

E: info.jnis@bmjgroup.com

Guidelines for authors and reviewers

Full instructions are available online at <http://JNIS.bmj.com/fora>. Articles must be submitted electronically <http://submit-JNIS.bmj.com>. Authors retain copyright but are required to grant JNIS an exclusive licence to publish <http://JNIS.bmj.com/fora/licence.dtl>

ISSN: 1759-8478 (print)

ISSN: 1759-8486 (online)

Disclaimer: While every effort is made by the publishers and editorial board to see that no inaccurate or misleading data, opinions, or statements appear in this Journal, they wish to make it clear that the data and opinions appearing in the articles and advertisements herein are the responsibility of the contributor or advertiser concerned.

Accordingly, the publishers and the Society of NeuroInterventional Surgery, the editorial committee and their respective employees, officers and agents, accept no liability whatsoever for the consequences of any such inaccurate or misleading data, opinion or statement. While every effort is made to ensure that drug doses and other quantities are presented accurately, readers are advised that new methods and techniques involving drug usage, described within this Journal, should only be followed in conjunction with the drug manufacturer's own published literature.

Copyright: © 2012 Society of NeuroInterventional Surgery. All rights reserved; no part of this publication may be reproduced, stored in a retrieval system or transmitted in any form or by any means, electronic, mechanical, photocopying, recording or otherwise without prior permission.

Journal of NeuroInterventional Surgery is published by BMJ Publishing Group Ltd, typeset by TNQ Books & Journals, Chennai, India and printed in the UK on acid-free paper by Latimer Trend & Co Ltd, Plymouth.

Journal of NeuroInterventional Surgery (ISSN 1759-8478) is published quarterly by BMJ Publishing Group and is distributed in the USA by Air Business Ltd. Periodicals postage paid at Jamaica NY 11431. POSTMASTER: send address changes to Journal of NeuroInterventional Surgery, Air Business Ltd, c/o Worldnet Shipping Inc., 156-15, 146th Avenue, 2nd Floor, Jamaica, NY 11434, USA.

Editorial

235 Interventional Management of Stroke III Trial: establishing the foundation

O O Zaidat, M A Lazzaro, R Gupta, D R Yavagal, P A Rasmussen, J A Hirsch, A C Castonguay, R W Tarr

Editorial commentary

238 Benefits of a multidisciplinary environment for neurointerventional training: fellows' perspectives

A M Spiotta, T Sivapatham, M S Hussain, S I Moskowitz, P A Rasmussen, T J Masaryk, F K Hui

Point-Counterpoint

241 Introduction to Wintermark/González Point-Counterpoint

K A Blackham

242 Low signal, high noise and large uncertainty make CT perfusion unsuitable for acute ischemic stroke patient selection for endovascular therapy

R G González

246 Does perfusion imaging add value compared with plain parenchymal and vascular imaging?

G Zhu, T Jovin, A Aghaebrahim, P Michel, W Zhang, M Wintermark

Standards

251 Head, neck, and brain tumor embolization guidelines

E J Duffis, C D Gandhi, C J Prestigiacomo, T Abruzzo, F Albuquerque, K R Bulsara, C P Derdeyn, J F Fraser, J A Hirsch, M S Hussain, H M Do, M V Jayaraman, P M Meyers, S Narayanan, on behalf of the Society for Neurointerventional Surgery

Ischemic stroke

256 Parenchymal hematoma and total lesion volume in combined IV/IA revascularization stroke therapy

H Tao, G Ramadas, J Carrozzella, P Khatri, J Broderick, J Spilker, T Tomsick, for the IMS Investigators

261 CT perfusion-guided patient selection for endovascular treatment of acute ischemic stroke is safe and effective

A Turk, J A Magarik, I Chaudry, R D Turner, J Nicholas, C A Holmstedt, J Chalela, A Hays, C Lazaridis, E Jauch, M Chimowitz, T Turan, R Adams

266 Endovascular therapy for acute basilar artery occlusion: a review of the literature

A M Mortimer, M Bradley, S A Renowden

274 Stenting of acute and subacute intracranial vertebrobasilar arterial occlusive lesions

A Kansara, P Pandey, A Tiwari, M Rayes, S Narayanan, A R Xavier

Hemorrhagic stroke

281 Stent assisted coiling of the ruptured wide necked intracranial aneurysm

Y M Lodi, J G Latorre, Z El-Zammar, A Swarnkar, E Deshaies, R D Fessler

287 Improved delivery of the Neuroform 3 stent: technical note

A S Ferrell, K Golshani, A Zomorodi, T P Smith, G W Britz

Neuroimaging

291 Evaluation of cerebral artery perforators and the pipeline embolization device using optical coherence tomography

D K Lopes, A K Johnson

New devices

295 The Trevo device: preclinical data of a novel stroke thrombectomy device in two different animal models of arterial thrombo-occlusive disease



R G Nogueira, E I Levy, M Gounis, A H Siddiqui

301 Utilization of the Neuron 6 French 0.053 inch inner luminal diameter guide catheter for treatment of cerebral vascular pathology: continued experience with ultra distal access into the cerebral vasculature

N Chaudhary, A S Pandey, B G Thompson, D Gandhi, S A Ansari, J J Gemmete

MORE CONTENTS ►



This article has been chosen by the Editor to be of special interest or importance and is freely available online.



Articles carrying the Unlocked Logo are freely available online under the BMJ Journals unlocked scheme. See <http://JNIS.bmj.com/info/unlocked.dtl>

C O P E COMMITTEE ON PUBLICATION ETHICS

This journal is a member of and subscribes to the principles of the Committee on Publication Ethics

www.publicationethics.org.uk



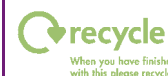

Basic science

- 307** Preclinical acute ischemic stroke modeling
*M Mehra, N Henninger, J A Hirsch, J Chueh,
A K Wakhloo, M J Gounis*

PostScript

- 314** Letter to the editor: Author's response to Pipeline, aneurysms and the FDA
D F Kallmes, H J Cloft, D Fiorella
- 314** Letter to the editor: Pipeline, aneurysms and the FDA
J A Hirsch, R V Chandra, T M Leslie-Mazwi

Miscellaneous

- 286** Correction

Electronic pages**Case reports**

- e11** Endovascular management of symptomatic vertebral artery origin stenosis in the presence of an acute thrombus
A O Amole, M S Akdol, C E Wood, S G Keyrouz, E Erdem
- e12** Paradoxical embolus to the brain from embolization of a carotid body tumor
J J Gemmete, A S Pandey, N Chaudhary, T A Potti
- e13** Over-the-catheter retrieval of a retained microcatheter following Onyx embolization: a technical report
C B Newman, M S Park, C W Kerber, M L Levy, J D Barr, R S Pakbaz
- e14** Transvenous embolization of a pediatric pial arteriovenous fistula
D Cooke, J Tatum, H Farid, C Dowd, R Higashida, V Halbach
- e15** Successful Onyx embolization of life threatening traumatic posterior jugal artery fistula following mandibular fracture
A V Maioriello, D J Stanley, T Ho, W W Ashley
- e16** Zygomatico-orbital intra-arterial melphalan infusion for intraocular retinoblastoma
D Cooke, H Farid, W Kim, C Dowd, R Higashida, V Halbach
- e17** Facet arthrography of a cervical synovial cyst
K Tofuku, H Koga, S Komiya
- e18** The novel use of Onyx for the rapid treatment of a traumatic carotid injury
C D Gandhi, A El-Gengahy, O E Cornett-Thompson, J Kraus, C J Prestigiacomo
- e19** Developmental venous anomaly coexisting with a true arteriovenous malformation: a rare clinical entity
E Erdem, A O Amole, M S Akdol, R S Samant, G M Yaşargil
- e20** Particle embolization of the bilateral superior and inferior alveolar arteries for life threatening dental socket hemorrhage
N Pham, T Sivapatham, M S Hussain, T Bhalla, T J Masaryk, F K Hui



Receive regular table of contents by email. Register using this QR code.