



Cover image: Low-profile visible intraluminal support device demonstrating its helical wind design. From Turner, page 157.

Editor

Robert W Tarr (USA)

Associate Editors

Felipe Albuquerque (USA)
David Fiorella (USA)
Joshua Hirsch (USA)
Charles Prestigiacomo (USA)
Osama Zaidat (USA)

Assistant Editor, Point-Counterpoint Section

Kristine Blackham (USA)

Assistant Editor, Book Review Section

Albert Yoo (USA)

SNIS Executive Director

Marie Williams, CAE

Editorial Office

Journal of NeuroInterventional Surgery BMJ Publishing Group Ltd
BMA House
Tavistock Square
London, WC1H 9JR, UK

T: +44 (0)20 7383 6170

F: +44 (0)20 7383 6668

E: info.jnis@bmjgroup.com

Guidelines for authors and reviewers

Full instructions are available online at <http://JNIS.bmj.com/fora>. Articles must be submitted electronically <http://submit-JNIS.bmj.com>. Authors retain copyright but are required to grant JNIS an exclusive licence to publish <http://JNIS.bmj.com/fora/licence.dtl>

ISSN: 1759-8478 (print)

ISSN: 1759-8486 (online)

Disclaimer: While every effort is made by the publishers and editorial board to see that no inaccurate or misleading data, opinions, or statements appear in this Journal, they wish to make it clear that the data and opinions appearing in the articles and advertisements herein are the responsibility of the contributor or advertiser concerned.

Accordingly, the publishers and the Society of NeuroInterventional Surgery, the editorial committee and their respective employees, officers and agents, accept no liability whatsoever for the consequences of any such inaccurate or misleading data, opinion or statement. While every effort is made to ensure that drug doses and other quantities are presented accurately, readers are advised that new methods and techniques involving drug usage, described within this Journal, should only be followed in conjunction with the drug manufacturer's own published literature.

Copyright: © 2013 Society of NeuroInterventional Surgery. All rights reserved; no part of this publication may be reproduced, stored in a retrieval system or transmitted in any form or by any means, electronic, mechanical, photocopying, recording or otherwise without prior permission.

Journal of NeuroInterventional Surgery is published by BMJ Publishing Group Ltd, typeset by Techset, India and printed in the UK.

Journal of NeuroInterventional Surgery (ISSN 1759-8478) is published bimonthly by BMJ Publishing Group and is distributed in the USA by Air Business Ltd. Periodicals postage paid at Jamaica NY 11431. POSTMASTER: send address changes to Journal of NeuroInterventional Surgery, Air Business Ltd, c/o Worldnet Shipping Inc., 156-15, 146th Avenue, 2nd Floor, Jamaica, NY 11434, USA.

Editorial commentary

93 Is this all there is?

C J Prestigiacomo

Commentaries

94 Should we stop testing for asymptomatic carotid atherosclerosis?

A Thapar, J Shalhoub, B Dharmarajah, A H Davies

97 The dark side of the moon

R W Tarr

Hemorrhagic stroke

99 Management of subarachnoid hemorrhage with intracerebral hematoma: clipping and clot evacuation versus coil embolization followed by clot evacuation

K de los Reyes, A Patel, J B Bederson, J A Frontera

104 Endovascular coils: properties, technical complications and salvage techniques

C S Eddleman, B G Welch, A Z Vance, K L Rickert, J A White, G L Pride, P D Purdy

110 Endovascular treatment of fusiform intracranial aneurysms

K K Devulapalli, S A Chowdhry, N C Bambakidis, W Selman, D P Hsu

117 Trends in device-assisted aneurysm treatment at a single high-volume tertiary care center

A M Spiotta, F K Hui, S I Moskowitz

Ischemic stroke

121 Pre-intervention triage incorporating perfusion imaging improves outcomes in patients undergoing endovascular stroke therapy: a comparison with the device trials

A T Rai, K Raghuram, J Domico, G Hobbs, J Carpenter

128 Mechanical embolectomy for treatment of large vessel acute ischemic stroke in children

J Tatum, H Farid, D Cooke, H Fullerton, W Smith, R Higashida, V V Halbach, C Dowd

135 Incidence and outcome of procedural distal emboli using the Penumbra thrombectomy for acute stroke

A Todo, A Minaeian, R Sahni, K H Chao

139 The capillary index score: rethinking the acute ischemic stroke treatment algorithm. Results from the Borgess Medical Center Acute Ischemic Stroke Registry

F Al-Ali, A Jefferson, T Barrow, T Cree, S Louis, K Luke, K Major, D Nemeth, S Smoker, S Walker

144 Intravenous heparin for the treatment of intraluminal thrombus in patients with acute ischemic stroke: a case series

M Mokin, T Kass-Hout, O Kass-Hout, V Radovic, A H Siddiqui, E I Levy, K V Snyder

Head and neck

151 Current treatment strategies for epistaxis: a multidisciplinary approach

P A Shukla, N Chan, E J Duffis, J A Eloy, C J Prestigiacomo, C D Gandhi

New devices

157 Low-profile visible intraluminal support device: immediate outcome of the first three US cases

R D Turner, A Turk, I Chaudry

161 Occurrence of angiographic femoral artery complications after vascular closure with Mynx and AngioSeal

K M Fargen, G J Velat, M F Lawson, C A Ritchie, C Firment, B L Hoh, J A Bennett, J Mocco

Basic science

165 Brain temperature changes during selective cooling with endovascular intracarotid cold saline infusion: simulation using human data fitted with an integrated mathematical model

M A H Neimark, A A Konstas, L Lee, A F Laine, J Pile-Spellman, J Choi

Scan here to listen to a podcast with Jennifer Frontera on this issue's Editor's Choice article



MORE CONTENTS ►



This article has been chosen by the Editor to be of special interest or importance and is freely available online.



This article has been made freely available online under the BMJ Journals Open Access scheme. See <http://JNIS.bmj.com/site/about/guidelines.xhtml#open>



COMMITTEE ON PUBLICATION ETHICS

This journal is a member of and subscribes to the principles of the Committee on Publication Ethics

www.publicationethics.org.uk



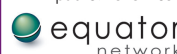

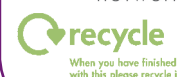

Receive regular table of contents by email. Register using this QR code.



Neuroimaging

- 172** Routine pre-procedure laboratory testing for patients undergoing outpatient cerebral angiography is not indicated
A T Rai, J Domico

Tumor embolization

- 177** Embolization of intra-axial hypervascular tumors with Onyx: report of three cases
G Dabus, J Pryor, G Spilberg, E A Samaniego, R G Nogueira

Electronic pages

Case reports

- e1** Transorbital direct puncture of the posterior cavernous sinus through the internal carotid artery for embolization of isolated cavernous sinus dural arteriovenous fistula
C-B Luo, M M H Teng, F-C Chang, W-Y Guo, C-Y Chang
- e2** Endovascular coil embolization of a very small ruptured aneurysm using a novel microangiographic technique: technical note
P Kan, P Yashar, C N Ionita, A Jain, S Rudin, E I Levy, A H Siddiqui
- e3** Successful detection of embologenic ulceration in a symptomatic non-hemodynamic intracranial stenosis using C-arm cone beam CT
R S Heller, A M Malek
- e4** Intracranial stenting as monotherapy in subarachnoid hemorrhage and sickle cell disease
A Ediriwickrema, T Williamson, R Hebert, C Matouk, M H Johnson, K R Bulsara
- e5** Onyx embolization of an extensive mandibular arteriovenous malformation via a dual lumen balloon catheter: a technical case report
J Fifi, Y Niimi, A Berenstein
- e6** In situ removal of the pipeline embolization device: the 'corking' and 'pseudo-corking' techniques
G P Colby, J F Gomez, L-M Lin, A R Paul, A L Coon
- e7** Coiling of a carotid cavernous sinus fistula via microsurgical venotomy: recommendation of a combined neurosurgical and endovascular approach
H-J Heiroth, B Turowski, N Etminan, H-J Steiger, D Hänggi
- e8** Detection of inferolateral trunk syndrome by neuromonitoring during catheter angiography with provocative testing
S Le, R Dodd, J López, V Nguyen, S C Cho, L Lee
- e9** Endovascular treatment with 'kissing' flow diverter stents of two unruptured aneurysms at a fenestrated vertebrobasilar junction
A Consoli, L Renieri, S Nappini, F Ricciardi, G Grazzini, G Scarpini, L Capaccioli, S Mangiafico
- e10** Stroke intervention for middle cerebral artery thrombus in a young patient with an ipsilateral Spetzler—Martin grade V arteriovenous malformation
A A Abba, T M Dumont, P Kan, L N Hopkins, A H Siddiqui, E I Levy