



Cover image: Gross anatomy as well as 2D and 3D optical endothelial sections of a human ex vivo vascular model. From Kwok *et al.*, page 394.

Editor
Robert W Tarr

Associate Editors

Felipe Albuquerque
Michael Chen
Dave Fiorella
Rishi Gupta
Joshua Hirsch
Italo Linfante
William Mack
J Mocco
Ansaar Rai

Assistant Editor, Point-Counterpoint Section

Kristine Blackham

Assistant Editor, Book Review Section

Albert Yoo

Assistant Editor, Basic Science

Matthew Gounis

SNIS Executive Director

Marie Williams

Editorial Office

Journal of NeuroInterventional Surgery BMJ
Publishing Group Ltd
BMA House
Tavistock Square
London, WC1H 9JR, UK

T: +44 (0)20 7383 6170

E: info.jnis@bmjgroup.com

Guidelines for authors and reviewers

Full instructions are available online at <http://JNIS.bmj.com/fora>. Articles must be submitted electronically <http://mc.manuscriptcentral.com/jnis>. Authors retain copyright but are required to grant JNIS an exclusive licence to publish <http://JNIS.bmj.com/fora/licence.dtl>

ISSN: 1759-8478 (print)

ISSN: 1759-8486 (online)

Disclaimer: While every effort is made by the publishers and editorial board to see that no inaccurate or misleading data, opinions, or statements appear in this Journal, they wish to make it clear that the data and opinions appearing in the articles and advertisements herein are the responsibility of the contributor or advertiser concerned.

Accordingly, the publishers and the Society of NeuroInterventional Surgery, the editorial committee and their respective employees, officers and agents, accept no liability whatsoever for the consequences of any such inaccurate or misleading data, opinion or statement. While every effort is made to ensure that drug doses and other quantities are presented accurately, readers are advised that new methods and techniques involving drug usage, described within this Journal, should only be followed in conjunction with the drug manufacturer's own published literature.

Copyright: © 2014 Society of NeuroInterventional Surgery. All rights reserved; no part of this publication may be reproduced, stored in a retrieval system or transmitted in any form or by any means, electronic, mechanical, photocopying, recording or otherwise without prior permission.

Journal of NeuroInterventional Surgery is published by BMJ Publishing Group Ltd, typeset by Techset, India and printed in the US.

Journal of NeuroInterventional Surgery (ISSN 1759-8478) is published ten times a year by BMJ Publishing Group and is distributed in the USA by Air Business Ltd. Periodicals postage paid at Jamaica NY 11431. POSTMASTER: send address changes to Journal of NeuroInterventional Surgery, Air Business Ltd, c/o Worldnet Shipping Inc., 156-15, 146th Avenue, 2nd Floor, Jamaica, NY 11434, USA.

Editor's column

329 Kafkaesque
M Chen

Commentary

332 Changing our culture: adopting the military aviation safety system
C W Kerber

Hemorrhagic stroke

342 A predictive model of outcomes during cerebral aneurysm coiling
K Bekelis, S Missios, T A MacKenzie, A Fischer, N Labropoulos, C Eskey

349 Cerebral aneurysm treatment is beginning to shift to low volume centers
W Brinjikji, G Lanzino, D F Kallmes, H J Cloft

353 Onyx embolization of infectious intracranial aneurysms
R Grandhi, N T Zwagerman, G Linares, E A Monaco III, T Jovin, M Horowitz, B T Jankowitz

357 The 'one and a half round microcatheterization technique' for stent-assisted coil embolization of intracranial aneurysm: technical case series
S Miyachi, N Matsubara, T Izumi, T Asai, T Yamanouchi, K Ota, K Oda, T Wakabayashi

Ischemic stroke

363 Primary stenting for acute ischemic stroke using the Enterprise vascular reconstruction device: early results
T M Dumont, S K Natarajan, J L Eller, J Mocco, W H Kelly Jr, K V Snyder, L N Hopkins, A H Siddiqui, E I Levy

373 Carotid artery stenting outcomes: do they correlate with antiplatelet response assays?
G C Sorkin, T M Dumont, M M Wach, J L Eller, M Mokin, S K Natarajan, M S Baxter, K V Snyder, E I Levy, L N Hopkins, A H Siddiqui

379 Endovascular reconstruction of vertebral artery occlusion prior to basilar thrombectomy in a series of six patients presenting with acute symptomatic basilar thrombosis
R D Ecker, C A Tsujiura, C B Baker, D Cushing

Clinical neurology

384 Improvement of working memory after stenting for cervicocerebral artery stenosis
Z-J He, B Qin, Z Cui, F Liu, P Qi, J Lu, J-C Liu, L-J Wang, P Zeng, D-M Wang

389 Non-saccular vertebrobasilar aneurysms and dolichoectasia: a systematic literature review
M Shapiro, T Becske, H A Riina, E Raz, D Zumofen, P K Nelson

Basic science

394 Human placenta as an ex vivo vascular model for neurointerventional research
J C K Kwok, W Huang, W-C Leung, S-K Chan, K-Y Chan, K-M Leung, A C H Chu, A K N Lam

New devices

400 Double-lumen arterial balloon catheter technique for Onyx embolization of dural arteriovenous fistulas: initial experience
A H Y Chiu, G Aw, J D Wenderoth



MORE CONTENTS ▶



This article has been chosen by the Editor to be of special interest or importance and is freely available online.



This article has been made freely available online under the BMJ Journals Open Access scheme. See <http://jnis.bmj.com/site/about/guidelines.xhtml#open>



This journal is a member of and subscribes to the principles of the Committee on Publication Ethics

<http://publicationethics.org/>



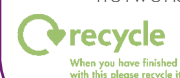

Receive regular table of contents by email. Register using this QR code.



Head and neck

- 405** Endovascular treatment for traumatic scalp arteriovenous fistulas: results with Onyx embolization

G Dabus, R Pizzolato, E Lin, A Kreusch, I Linfante

Electronic pages

- e31** The history of INSTOR

JJ "Buddy" Connors

- e32** Successful treatment of extensive cerebral venous sinus thrombosis using a combined approach with Penumbra aspiration system and Solitaire FR retrieval device

R Raychev, S Tateshima, S Rastogi, A Balgude, B Yafeh, J L Saver, P M Vespa, M Buitrago, G Duckwiler

- e33** Entrapment of a micro-guidewire during stenting of basilar stenosis

N Ma, L Liu, T-J Wang, X-T Xu, Z-R Miao

- e34** Target delineation for radiosurgery of a small brain arteriovenous malformation using high-resolution contrast-enhanced cone beam CT

I M J van der Bom, M J Gounis, L Ding, A L Kühn, D Goff, A S Puri, A K Wakhloo