



**Cover image:** Registered dual vessel fusion demonstrating separate MCA and PCA compartmental supply to an AVM. From Li *et al.* page 667.

**Editor**

Robert W Tarr

**Associate Editors**

Felipe Albuquerque  
Michael Chen  
Dave Fiorella  
Rishi Gupta  
Joshua Hirsch  
Italo Linfante  
William Mack  
J Mocco  
Ansaar Rai

**Assistant Editor, Point-Counterpoint Section**

Kristine Blackham

**Assistant Editor, Book Review Section**

Albert Yoo

**Assistant Editor, Basic Science**

Matthew Gounis

**SNIS Executive Director**

Marie Williams

**Editorial Office**

Journal of NeuroInterventional Surgery BMJ  
Publishing Group Ltd  
BMA House  
Tavistock Square  
London, WC1H 9JR, UK

T: +44 (0)20 7383 6170

E: [info.jnis@bmjgroup.com](mailto:info.jnis@bmjgroup.com)

**Guidelines for authors and reviewers**

Full instructions are available online at <http://JNIS.bmj.com/fora>. Articles must be submitted electronically <http://mc.manuscriptcentral.com/jnis>. Authors retain copyright but are required to grant JNIS an exclusive licence to publish <http://JNIS.bmj.com/fora/licence.dtl>

ISSN: 1759-8478 (print)

ISSN: 1759-8486 (online)

Twitter: @JNIS\_BMJ

**Disclaimer:** While every effort is made by the publishers and editorial board to see that no inaccurate or misleading data, opinions, or statements appear in this Journal, they wish to make it clear that the data and opinions appearing in the articles and advertisements herein are the responsibility of the contributor or advertiser concerned.

Accordingly, the publishers and the Society of NeuroInterventional Surgery, the editorial committee and their respective employees, officers and agents, accept no liability whatsoever for the consequences of any such inaccurate or misleading data, opinion or statement. While every effort is made to ensure that drug doses and other quantities are presented accurately, readers are advised that new methods and techniques involving drug usage, described within this Journal, should only be followed in conjunction with the drug manufacturer's own published literature.

**Copyright:** © 2014 Society of NeuroInterventional Surgery. All rights reserved; no part of this publication may be reproduced, stored in a retrieval system or transmitted in any form or by any means, electronic, mechanical, photocopying, recording or otherwise without prior permission.

Journal of NeuroInterventional Surgery is published by BMJ Publishing Group Ltd, typeset by Techset, India and printed in the US.

Journal of NeuroInterventional Surgery (ISSN 1759-8478) is published ten times a year by BMJ Publishing Group and is distributed in the USA by Air Business Ltd. Periodicals postage paid at Jamaica NY 11431. POSTMASTER: send address changes to Journal of NeuroInterventional Surgery, Air Business Ltd, c/o Worldnet Shipping Inc., 156-15, 146th Avenue, 2nd Floor, Jamaica, NY 11434, USA.

**Editor's column**

**643** The road not taken  
*I Linfante*

**Ischemic stroke**

**645** Endovascular recanalization of complete subacute to chronic atherosclerotic occlusions of intracranial arteries  
*A Aghaebrahim, T Jovin, A P Jadhav, A Noorian, R Gupta, R G Nogueira*

**649** Mechanical thrombectomy with the Solitaire stent: is there a learning curve in achieving rapid recanalization times?  
*M Eesa, P A Burns, M A Almekhlafi, B K Menon, J H Wong, A Miitha, W Morrish, A M Demchuk, M Goyal*

**652** Transcervical access in acute ischemic stroke  
*A P Jadhav, M Ribo, R Grandhi, G Linares, A Aghaebrahim, T G Jovin, B T Jankowitz*

**Hemorrhagic stroke**

**658** Morphologic and hemodynamic analysis of paraclinoid aneurysms: ruptured versus unruptured  
*J Liu, J Xiang, Y Zhang, Y Wang, H Li, H Meng, X Yang*

**664** Is aneurysm repair justified for the patients aged 80 or older after aneurysmal subarachnoid hemorrhage?  
*N Sadamasu, M Koyanagi, H Fukuda, M Chin, A Handa, S Yamagata*

**Neuroimaging**

**667** Evaluation of cerebral arteriovenous malformation using 'dual vessel fusion' technology  
*L Sheng, J Li, H Li, G Li, G Chen, W Xiang, Q Wang, Z Gan, Q Sun, B Yan, J Beilner, L-T Ma*

**672** Reducing radiation dose while maintaining diagnostic image quality of cerebral three-dimensional digital subtraction angiography: an in vivo study in swine  
*M S Pearl, C M Torok, S A Messina, M Radvany, S N Rao, T Ehtiasi, C B Thompson, P Gailloud*

**Basic science**

**677** Exploring the efficacy of cyclic vs static aspiration in a cerebral thrombectomy model: an initial proof of concept study  
*S Simon, C P Grey, T Massenzo, D G Simpson, P W Longest*

**Clinical neurology**

**684** Seizure control for intracranial arteriovenous malformations is directly related to treatment modality: a meta-analysis  
*J F Baranoski, R A Grant, L J Hirsch, P Visintainer, J L Gerrard, M Günel, C C Matouk, D D Spencer, K R Bulsara*

**Head and neck**

**691** Percutaneous sclerotherapy with ethanolamine oleate for lymphatic malformations of the head and neck  
*M D Alexander, R A McTaggart, O A Choudhri, M L Marcellus, H M Do*

**695** Percutaneous sclerotherapy with ethanolamine oleate for venous malformations of the head and neck  
*M D Alexander, R A McTaggart, O A Choudhri, M L Marcellus, H M Do*

**699** Percutaneous trigeminal rhizotomy in a biplane angi suite: technical assessment  
*K R Rose, J J Stone, Z Ren, H Wang, B S Jahromi*

Scan here to listen to a podcast with Raul Nogueira on this issue's Editor's Choice article.

**MORE CONTENTS ►**



This article has been chosen by the Editor to be of special interest or importance and is freely available online.



This article has been made freely available online under the BMJ Journals Open Access scheme. See <http://JNIS.bmj.com/site/about/guidelines.xhtml#open>



This journal is a member of and subscribes to the principles of the Committee on Publication Ethics

<http://publicationethics.org/>



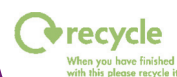

Receive regular table of contents by email. Register using this QR code.



---

**New devices**

- 704** Modified balloon assisted coil embolization for the treatment of intracranial and cervical arterial aneurysms using coaxial dual lumen balloon microcatheters: initial experience  
*B D Jagadeesan, F Siddiq, A W Grande, R P Tummala*
- 

**Spine**

- 708** Spinal cord stimulators in an outpatient interventional neuroradiology practice  
*J Padwal, M M Georgy, B A Georgy*
- 

**Socioeconomics**

- 712** Diagnostic carotid and cerebral angiography: a historical summary of the evolving changes in coding and reimbursement in a complex procedure family  
*W D Donovan, T M Leslie-Mazwi, E Silva III, H H Woo, G N Nicola, R M Barr, J A Bello, R Tu, J A Hirsch*
- 718** Affordable care 2014: a tale of two boards  
*J A Hirsch, R M Barr, G McGinty, G N Nicola, P W Schaefer, E Silva III, L Manchikanti*

---

**Electronic pages**

- e44** Direct puncture sclerotherapy of a thoracic duct cyst presenting as an enlarging left supraclavicular mass  
*Y Kadkhodayan, M Yano, DeWitte T Cross III*
- e45** Tentorial dural arteriovenous fistula manifesting as contralateral trigeminal neuralgia: resolution after transarterial Onyx embolization  
*X Lu, X Qin, L Ni, J Chen, F Xu*
- e46** Cerebral arteriopathy associated with Arg179His ACTA2 mutation  
*M R Amans, C Siout, C Fox, J Narvid, S W Hetts, D L Cooke, R T Higashida, C F Dowd, H McSwain, V V Halbach*
- e47** Optic pathway infarct after Onyx HD 500 aneurysm embolization: visual pathway ischemia from superior hypophyseal artery occlusion  
*J N Johnson, M Elhammad, J Post, J Pasol, K Ebersole, M A Aziz-Sultan*